CONTENTS OF VOLUME 61

ORIGINAL ARTICLES

The Anatomy and Physiology of the Lesser Circulation as Indicated by its Behavior in Health and Disease	*L. R. Sante, M.D.*	1
Peripheral Vascular Disease in the Lungs	*Robert P. Barden, M.D.* *David A. Cooper, M.D.*	17
Lung Function	*Robert D. Dripps, M.D.*	23
Conditions Which Result in Increased Pressure within the Lesser Circulation	*E. Allen Good, M.D.* *Thomas J. Dry, M.D.*	26
The Evaluation of the Lesser Circulation as Portrayed by the Roentgenogram	*W. Walter Wasson, M.D.*	30
The Value of Angiocardiography in Establishing the Diagnosis of Pericarditis with Effusion	*Robert G. Williams, M.D.* *Israel Steinberg, M.D.*	41 41
A Rapid Method of Roentgenologic Examination of the Small Intestine. A Preliminary Report	*Sydney Weintraub, M.D.* *Robert G. Williams, M.D.*	45
The Procurement and Critical Appraisal of the Width Diameter of the Midline Retrogastric Soft Tissues	*M. H. Poppel, M.D., F.A.C.R.* *A. Sheinmel, M.D.* *E. Mednick, M.D.*	56
Bone Sclerosis in Leukemia and in Nonleukemia Myelosis	*Frank Windholz, M.D.* *Sidney E. Foster, M.D.*	61
Lumbar Intervertebral Disc Protrusion Contralateral to the Side of Symptoms and Signs; Myelographic Verification in Two Cases	*J. P. Murphy, M.D.*	77
Bilateral Posttraumatic Ulnocuneiform Articulation	*Henry Milch, M.D.*	80
Mixed Tumors of the Palate	*Max Cutler, M.D.*	82
The Effect of Hyaluronidase on the Absorption of a Subcutaneously Deposited Radiopaque Substance	*Norman Simon, M.D.* *Lester Narins, M.D.*	91
Effect of Roentgen Rays upon Bartonella-Infected and Normal Rats	*Dorothy Neuhof Naiman, Ph.D.*	95
On the Association of Certain Hematomas with Myelencephalic Blebs in the House Mouse	*Arnold B. Grobman, Ph.D.*	98
A New Processing Room Accessory: The "Clip Drip" Tray	*Stanley H. Macht, M.D.*	100
Trifocal Glasses as an Aid to the Older Roentgenologist	*Ramsay Spillman, M.D.*	102
Some Medical and Roentgenological Aspects of Mass Chest Surveys	*Arthur C. Christie, M.D.*	147
The Value of Roentgenology in the Prognosis of Minimal Tuberculosis	*Archibald L. Cochrane* *Harold W. Campbell* *Samuel C. Stein*	153
Vertebral Angiography	*Oscar Sugar* *Lawrence B. Holden* *Chester B. Powell*	166
The Detection of Gastric Carcinoma by Photofluorographic Methods. Part I. Introduction	*John F. Roach* *Robert D. Sloan* *Russell H. Morgan*	183
The Detection of Gastric Carcinoma by Photofluorographic Methods. Part II. Equipment Design	*John F. Roach* *Robert D. Sloan* *Russell H. Morgan*	188
The Azygos Lobe: Its Involvement in Pulmonary Disease	*Emil Rothstein, M.D.*	195
Occurrence and Diagnosis of Dilatation of		

the Aorta Distal to the Area of Coarctation	*Felix G. Fleischner*	199
Left Atrial Calcification in Rheumatic Heart Disease	*Bernard S. Epstein, M.D.*	202
A Case of Bronchial Adenoma without Signs of Bronchial Obstruction, Concomitant with Minimal Pulmonary Tuberculosis	*Captain Gilbert H. Fletcher, M.C.* *Marion S. Lombard*	209
Intraluminal Diverticulum and Other Lesions Producing Intermittent Duodenal Obstruction or Stasis	*Richard E. Kinzer, M.D.*	212
The Roentgen Manifestations of Pancreatitis Complicating Mumps	*M. H. Poppel, M.D., F.A.C.R.* *Celia Bercow, M.D.*	219
Demonstration of Sinus Tracts, Fistulas and Infected Cavities by Lipiodol	*Major James M. Dell, Jr., M.C.*	223
Principles of Fast Electron Therapy in Cancer	*Erich M. Uhlmann, M.D., F.A.C.R.* *Lester S. Skaggs, Ph.D.*	232
Part Time Radiological Practice in Hospitals of Small Cities	*Willis S. Peck, M.D.*	236
Contribution to the Technique of Bronchography in Adults	*L. Walk*	243
Malleable Cones for Roentgen Therapy	*Robert S. Leighton, M.D.*	245
The Clinical and Roentgen Manifestations of Erythroblastosis Fetalis	*Max Ritvo, M.D.* *Irving A. Shauffer, M.D.* *Gerald Krosnick, M.D.*	291
Primary Hemangioma of the Skull: A Rare Cranial Tumor	*B. D. Wyke, M.B., B.S.*	302
Convolutional Markings in the Skull Roentgenograms of Patients with Headache	*Leo M. Davidoff, M.D.* *Harvey Gass, M.D.*	317
A Practical Serialograph for Intracranial Angiography	*Solomon Fineman, M.D., M.A.*	324
Unresolved Pneumonia: An Exclusion Diagnosis	*C. L. Hinkel, M.D., Med. Sc.D.*	335
Unfused Ossification Centers Associated with Pain in the Adult	*Paul C. Swenson, M.D.* *Daniel Wilner, M.D.*	341
Monostotic Fibrous Dysplasia	*George M. Wyatt, M.D.* *W. Spears Randall, M.D.*	354
Regional Ileitis (Cicatrizing Enteritis) of Prenatal Origin	*John S. Fetter, M.D.* *William L. Mills, M.D.*	366
Hodgkin's Disease: A Histopathological and Clinical Classification with Radiotherapeutic Response	*Philip F. Sahyoun, M.D.* *Stuart J. Eisenberg, M.D.*	369
The Roentgen Treatment of Cutaneous Carcinoma Involving Cartilage	*Leo M. Levi, M.D.*	380
The Treatment of Radiation Sickness and Adrenal Cortical Hormone (Desoxycorticosterone Acetate)	*Friedrich Ellinger, M.D.* *Bernard Roswit, M.D.* *Samuel M. Glasser, M.D.*	387
Depth Dose Measurements for 250 kv. Roentgen Rays	*Carl B. Braestrup* *Gordon H. Cameron* *Patricia McClement*	397
Spot Scanography: Method of Determining Bone Measurement	*Wilbur K. Mueller, M.D.* *John M. Higgason, M.D.*	402
Hemosiderosis of the Lung Due to Mitral Disease	*Eugene P. Pendergrass, M.D.* *Edwin L. Lame, M.D.* *Herman W. Ostrum, M.D.*	443
The Apical Form of Bronchopulmonary Cancer	*Dr. Nicolas Romano* *Dr. Rodolfo Eyherabide*	457
A Case of Carcinosarcoma of the Esophagus	*Arthur Purdy Stout, M.D.* *George H.Humphreys, II, M.D.* *Louis A. Rottenberg, M.D.*	461

Mass Roentgenological Survey of the Gastrointestinal Tract to Detect Cancer of the Stomach	*Sherwood Moore, M.D.*	470
Paraplegic Neuroarthropathy	*Julius Solovay, M.D.* *H. U. Solovay, M.D.*	475
Double Contour, Cupping and Spurring in Roentgenograms of Long Bones in Infants	*Kurt Glaser, M.D.*	482
Sesamoid Bones of the Hands and Feet	*Charles A. Hubay, M.D.*	493
Occupational Calcareous Peritendinitis of the Feet	*Clark F. Miller, M.D.*	506
Kaposi's Sarcoma	*William H. Boone, M.D.* *Emil A. Kratzman, M.D.*	511
Radium Therapy for Carcinoma of Bartholin's Glands	*Harry H. Bowing, M.D.* *Robert E. Fricke, M.D.* *Thomas J. Kennedy, M.D.*	517
Effects of Repeated Low Doses of Neutrons on the Estrous Cycle of the White Rat	*James L. Leitch, Ph.D.* *Douglas M. Gay, M.D.* *George A. Neville*	530
Pharmacological Reactions of Sera and Drugs Irradiated with Roentgen Rays of Varying Wavelength	*David I. Macht* *Marcus Ostro*	534
Thimble Chamber Calibration on Soft Roentgen Rays	*F. H. Day*	543
A Negative Feedback Dosage Rate Meter Using a Very Small Ionization Chamber	*H. E. Johns* *E. K. Darby* *J. J. S. Hamilton*	550
Roentgenographic Facsimile: A Rapid Accurate Method for Reproducing Roentgenograms at a Distance via Wire or Radio Transmission	*J. Gershon-Cohen, M.D.* *A. G. Cooley*	557
Techniques for Application of the Betatron to Medical Therapy	*H. Quastler* *G. D. Adams* *G. M. Almy* *S. M. Dancoff* *A. O. Hanson, D. W. Kerst,* *H. W. Koch* *L. H. Lanzl* *J. S. Laughlin* *D. E. Riesen* *C. S. Robinson, Jr.* *V. T. Austin* *T. G. Kerley* *E. F. Lanzl* *G. Y. McClure* *E. A. Thompson* *L. S. Skaggs*	591
The Role of Nitrogen Mustard (HN_2) as a Systemic Adjunct to the Radiation Therapy of Certain Malignant Diseases	*Bernard Roswit, M.D.* *Gustave Kaplan, M.D.*	626
Studies on Respiratory Mechanics	*Francis Polgar, M.D.*	637
Small Intestinal Pattern in Sprue and Similar Deficiency Diseases	*Alice Ettinger, M.D.*	658
Double Gallbladder	*Alfred P. Ingegno, M.D.* *John B. D'Albora, M.D.*	671
Co-existent Benign Gastric Ulcer and Adenocarcinoma of the Stomach	*John T. Brackin, M.D.* *Joseph M. Miller, M.D.*	677
Adenocarcinoma of the Jejunum	*P. B. Parsons, M.D.*	680
The Diagnosis of Spinal Meningiomas and		

Schwannomas by Myelography	*Ernest H. Wood, Jr., M.D.*	683
Osteogenesis Imperfecta Tarda	*Louis Pelner, M.D.* *J. N. Cohen, M.D.*	690
Roentgen Anatomy of Oblique Views of the Lumbar Spine	*Lewis E. Etter, M.D.* *N. C. Carabello, M.D.*	699
Roentgenologic Recognition of Radiopaque Sponges	*H. Stephens Weens, M.D.* *James V. Rogers, Jr., M.D.*	706
Sterile Pyuria	*Kile C. Hardesty, M.D.*	711
A Simple, Inexpensive Set of Prisms for Viewing Stereoscopic Roentgenograms	*Charles C. Gass, M.D.* *Capres S. Hatchett, M.D.*	715
The Possibilities and Limitations of Roentgen Diagnosis	*Leo G. Rigler, M.D.*	743
The Roentgen Findings in Intracranial Mass Lesions	*J. George Teplick, M.D.* *Philip Dorsey, M.D.*	762
Complete Block of the Lumbar Spinal Canal Due to Herniation of the Nucleus Pulposus	*Bernard S. Epstein*	775
The Roentgenologic Diagnosis of Prolapsed Gastric Mucosa	*Chapin Hawley, M.D.* *Paul D. Meyer, M.D.* *Benjamin Felson, M.D.*	784
Arachnodactyly (Marfan's Syndrome)	*Robert C. Moehlig, M.D.*	797
The Quantitative Evaluation of Bone Density	*Pauline Beery Mack* *Walter N. Brown, Jr.* *Hughes Daniel Trapp*	808
Subacute (Pseudotuberculous, Giant Cell) Thyroiditis and Its Treatment	*John D. Osmond, Jr., M.D.* *U. V. Portmann, M.D.*	826
Sarcoma of the Uterus	*Stanley B. Reich, M.D.*	830
Studies on the Metabolism of Radioisotopes by Various Fungi and Bacteria	*I. A. Pearson* *J. M. Hammer* *K. E. Corrigan* *H. S. Hayden*	839
Portable Projector for Roentgenograms	*Raymond A. Dillon, M.D.* *William P. Murphy, Jr., M.D.*	847

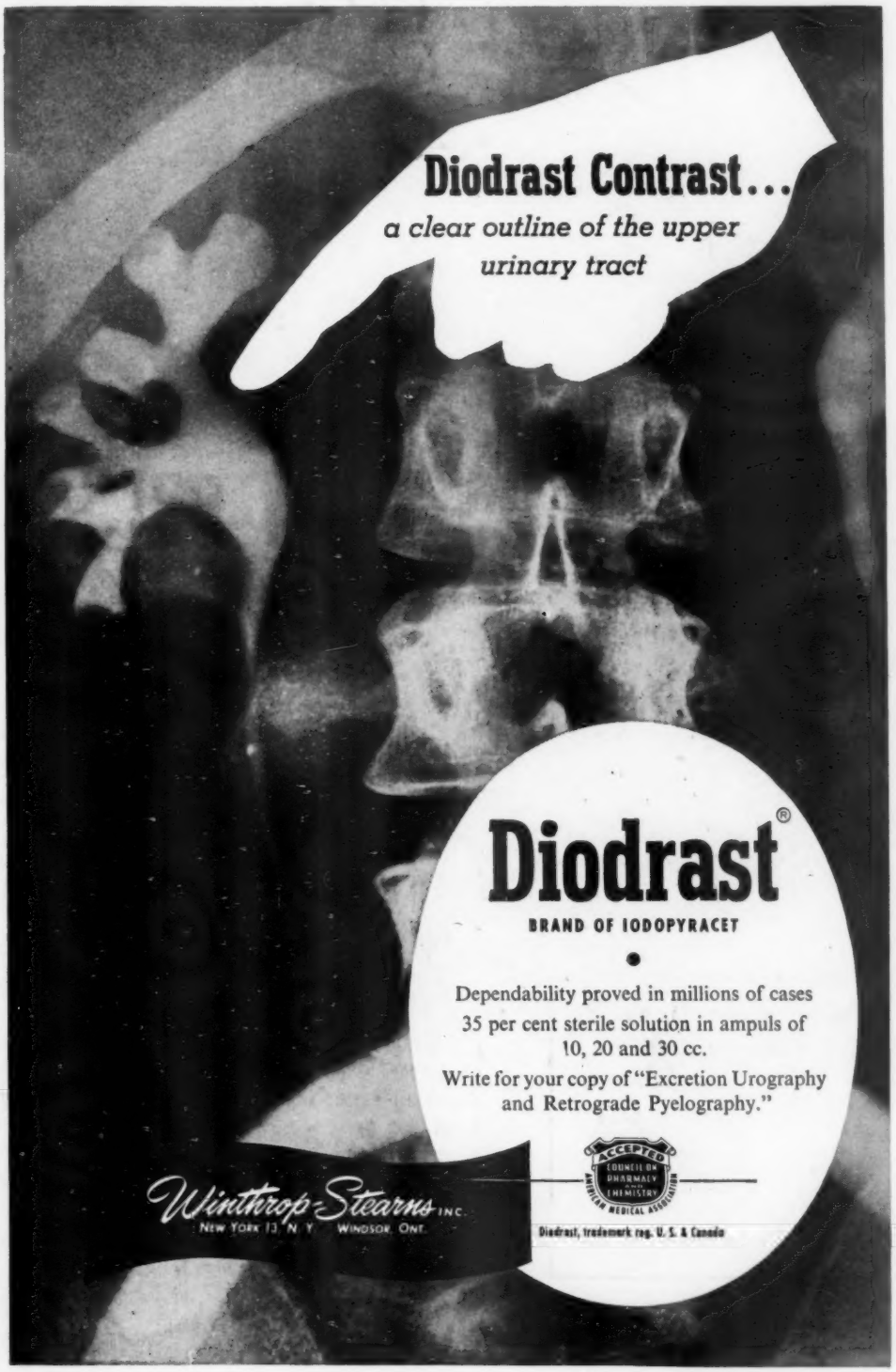
Diodrast Contrast...
a clear outline of the upper urinary tract
Diodrast®
BRAND OF IODOPYRACET
Dependability proved in millions of cases
35 per cent sterile solution in ampuls of 10, 20 and 30 cc.
Write for your copy of "Excretion Urography and Retrograde Pyelography."
ACCEPTED COUNCIL ON PHARMACY AND CHEMISTRY AMERICAN MEDICAL ASSOCIATION
Winthrop-Stearns INC.
NEW YORK 13, N. Y. WINDSOR, ONT.
Diodrast, trademark reg. U. S. & Canada

Standardize on STANDARD ACCESSORIES

write for our complete catalog specifications and prices

Everything from A to Z

Accessories and Supplies	Illuminators
Aprons and Gloves	Lamps
Barium Meal	Measuring Instruments
Bucky Diaphragms, Fittings	Meters
Cabinets	Protection Equipment
Cassettes	Screens
Cassette Holders	Stabilizers
Diagnostic Opaques	Stereoscopes
Darkroom Accessories	Tanks
Dryers	Timers
Films, X-ray	Valve Tubes
Fluoroscopes	X-ray Tubes

Standard's complete line of quality accessories and equipment fulfills every x-ray requirement. Only a few of the many different types of apparatus and constantly needed items are listed and shown here. Craftsmanship and dependability—the result of more than 30 years of service to the profession—and our nationally known policy of the lowest prices consistent with fine workmanship make it worth your while to Standardize on Standard equipment. Your orders and inquiries will be given prompt, understanding attention.

PIONEERS IN X-RAY EQUIPMENT for OVER 30 YEARS

Standard X-RAY COMPANY

1932 NORTH BURLING ST. CHICAGO 14, ILLINOIS